

What is the best diagnosis?

- A. Nodular hidradenoma
- B. Cutaneous Lymph Node
- C. Cutaneous Lymphadenoma
- D. Cutaneous Thymus Gland
- E. Spiradenoma

Spiradenoma

Circumscribed dermal nodule

Ectatic vascular spaces



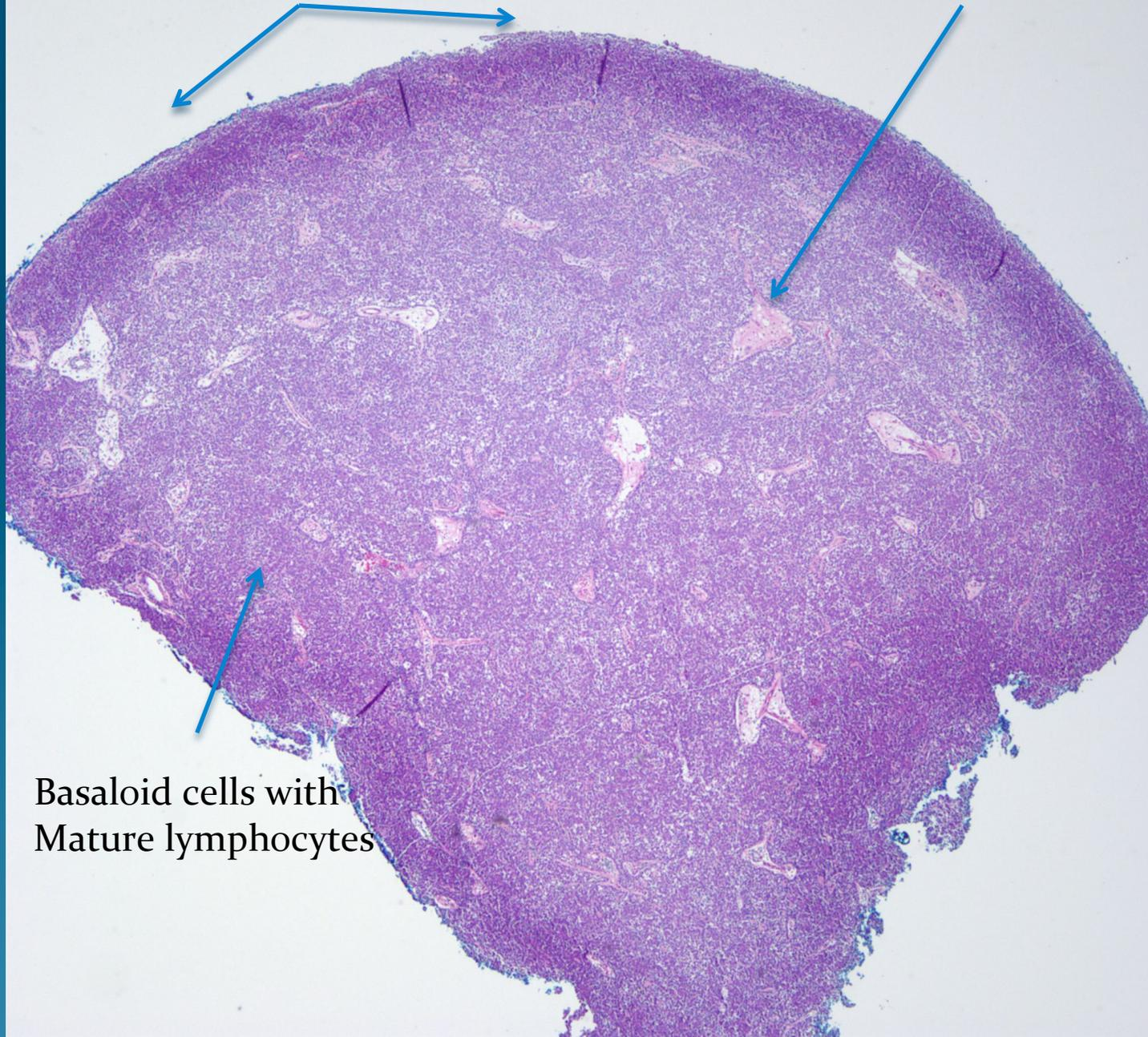

Basaloid cells with
Mature lymphocytes